SPM Course November 2020: Voxel-Based Morphometry



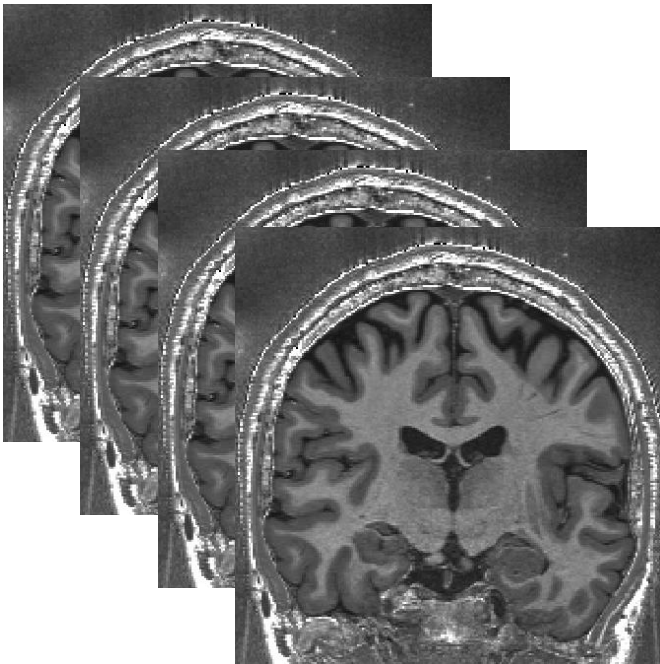

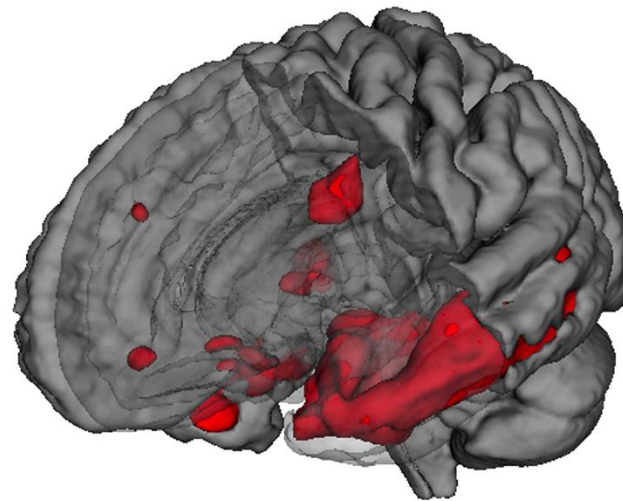

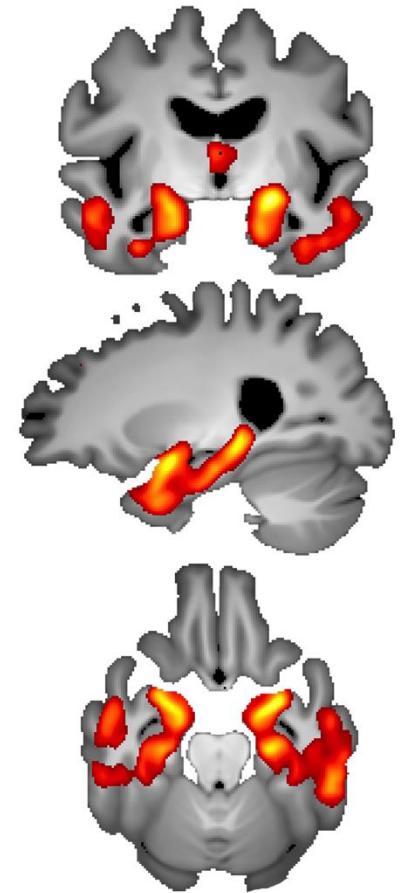

Dr Christian Lambert

Wellcome Centre for Human Neuroimaging, UCL

INTRODUCTION

What is VBM?

- Voxel-Based Morphometry:
 - Size and shape of the brain and its structures (*“morphometry”*)
 - Compared at a voxel wise level across a population



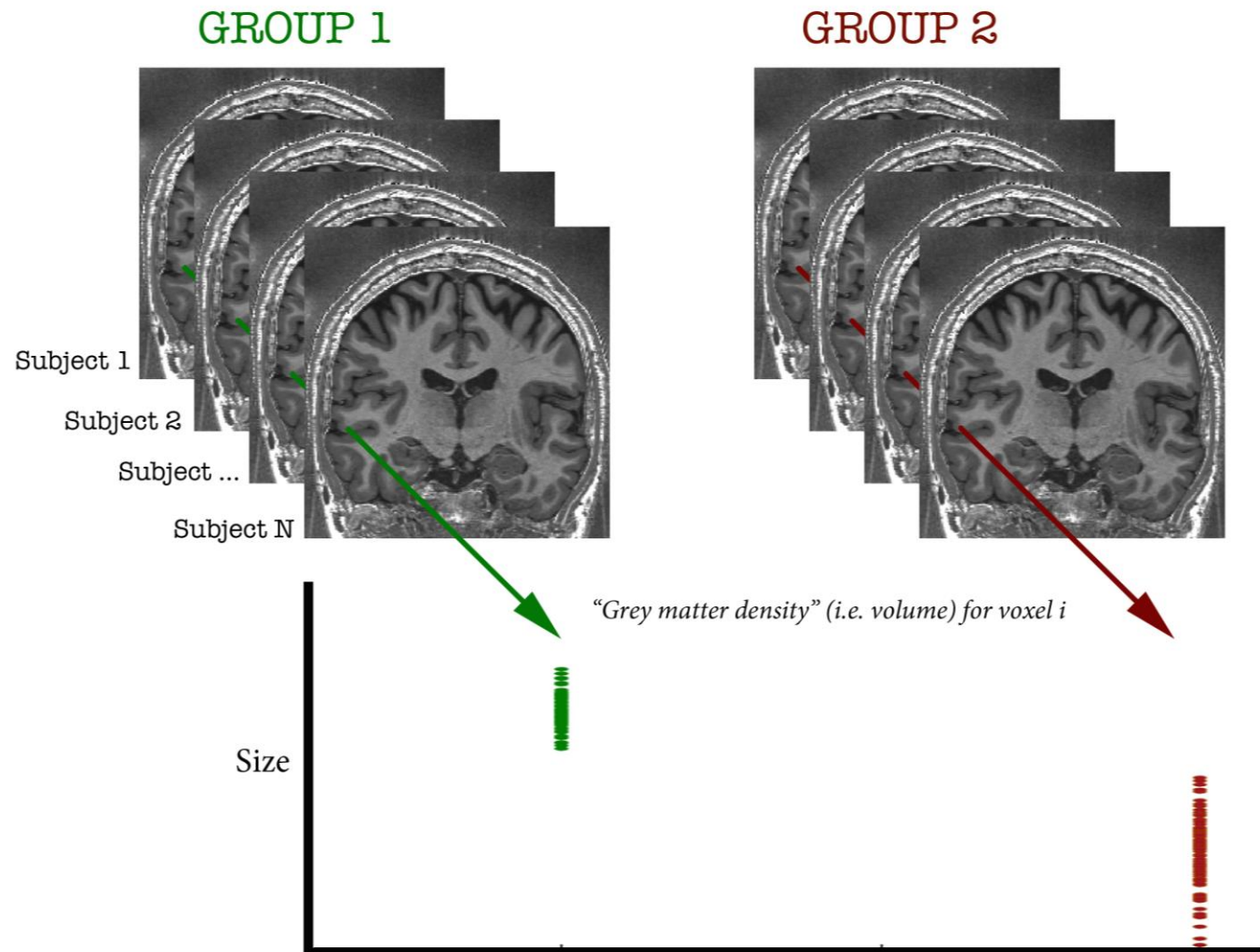

Examples applications of VBM

- Many scientifically or clinically interesting questions might relate to changes in local volume of anatomical regions of the brain
- For example, whether (and where) patterns of brain morphometry help to:
 1. Distinguish between groups (e.g. Alzheimer's vs. healthy controls)
 2. Explain changes seen in development and aging
 3. Identify plasticity, e.g. when learning new skills
 4. Find structural correlates (i.e. regions where the size correlates with scores, traits, genotype etc.,)

1. Phenotypic patterns of disease



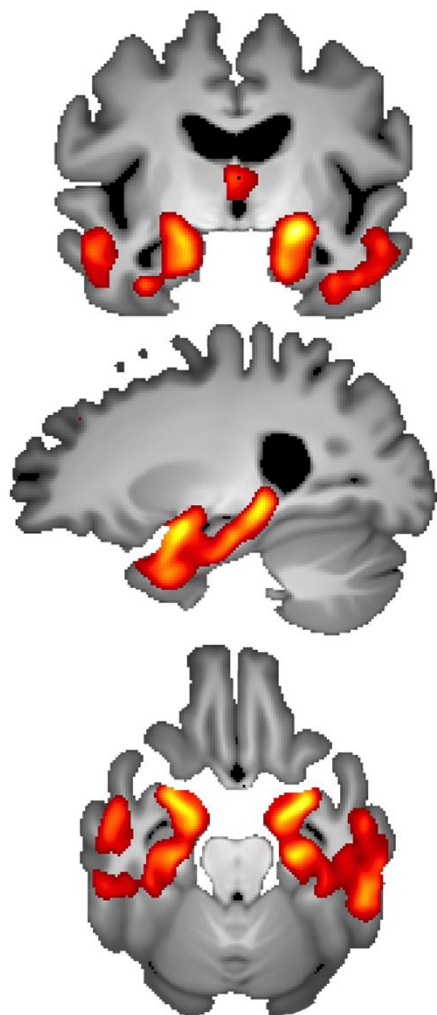

Atrophy - AD vs. healthy Controls (ADNI2 Dataset)

2. Ageing: GM atrophy



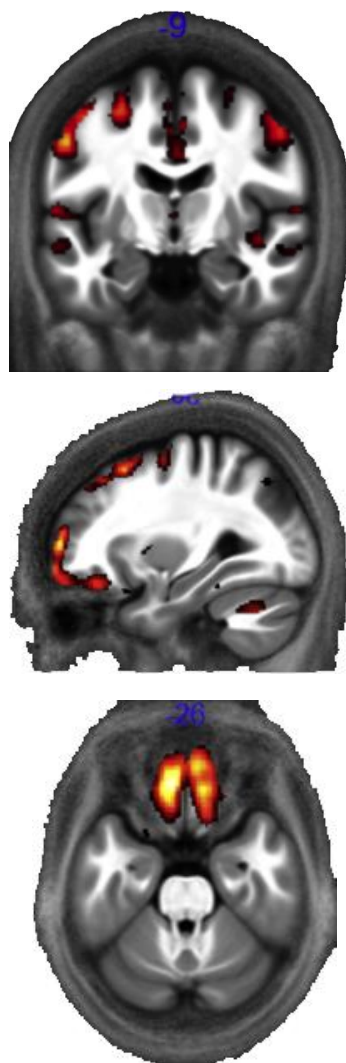

Callaghan et al., 2014

3. Plasticity: Juggling

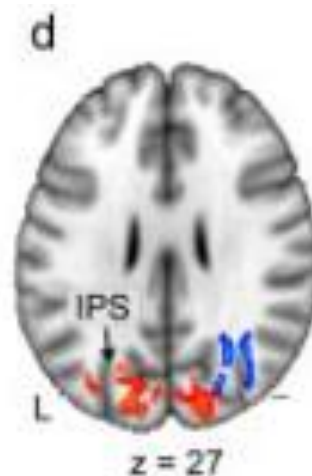

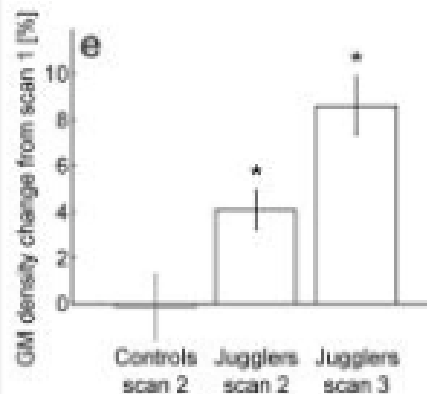

Scholz et al., 2009

4. Correlates: Political orientation

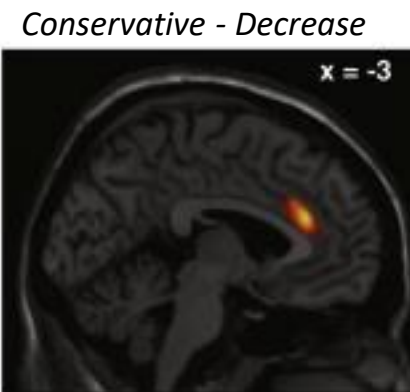

Conservative - Increase

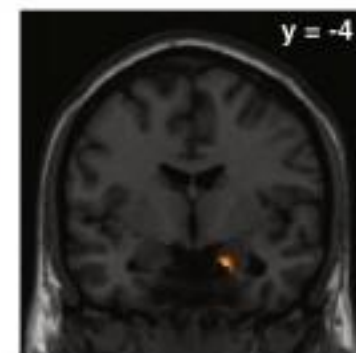

Kanai et al., 2011

Overview of SPM

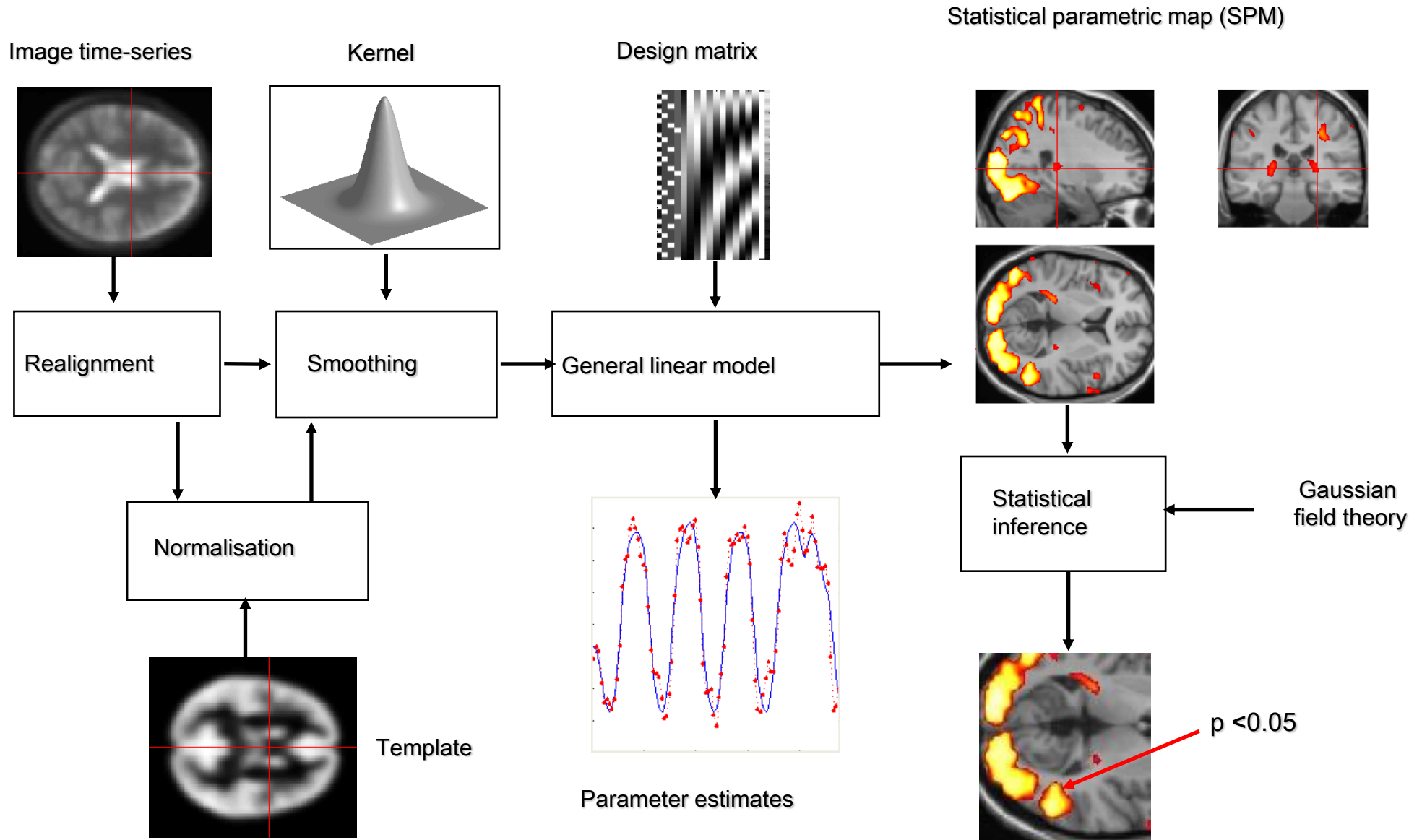

TISSUE SEGMENTATION

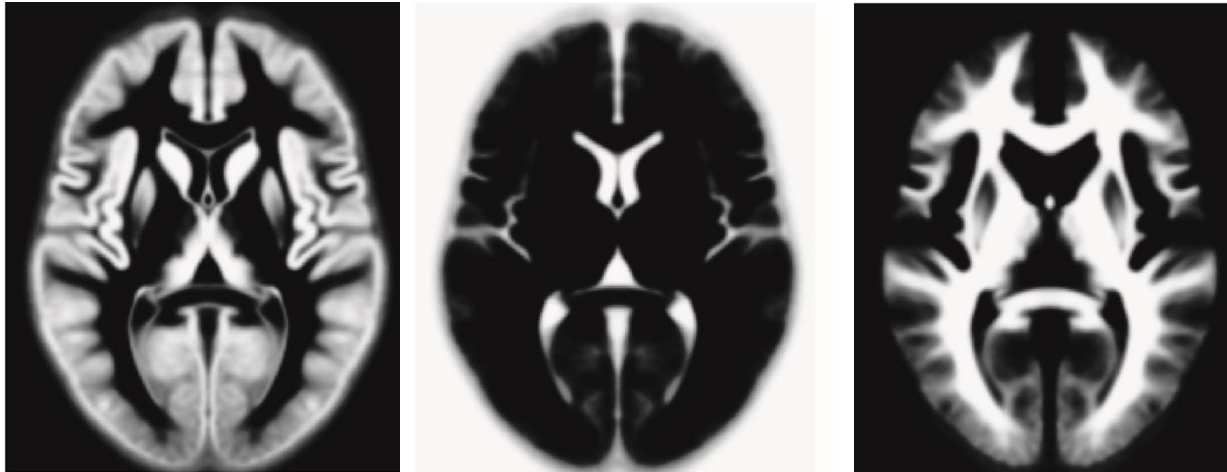

Tissue segmentation for VBM

- High-resolution MRI reveals fine structural detail in the brain, but not all of it reliable or interesting
 - Noise, intensity-inhomogeneity, vessels
 - MR Intensity is usually not quantitatively meaningful
 - Quantitative MRI is possible though, and promising, see *Voxel Based Quantification* (VBQ) e.g. Draganski et al. (2011) [PMID:21277375](https://pubmed.ncbi.nlm.nih.gov/21277375/)



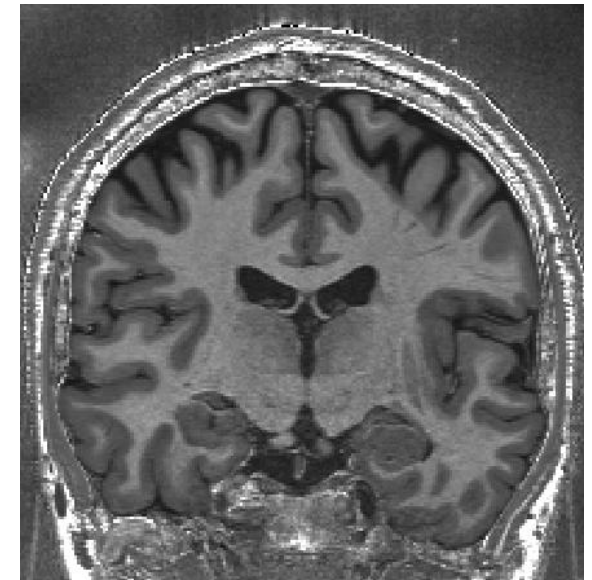

- Regional volumes of the three main tissue types: gray matter, white matter and CSF, are well-defined and potentially very interesting



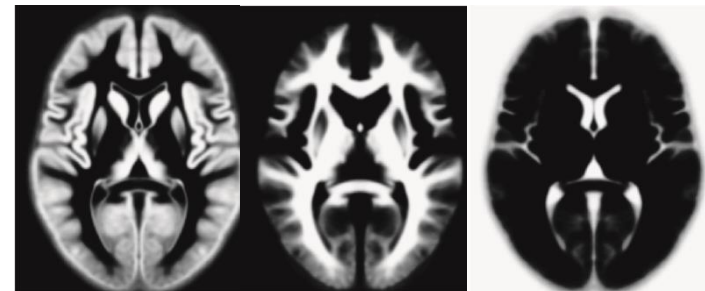

VOXEL BASED MORPHOMETRY



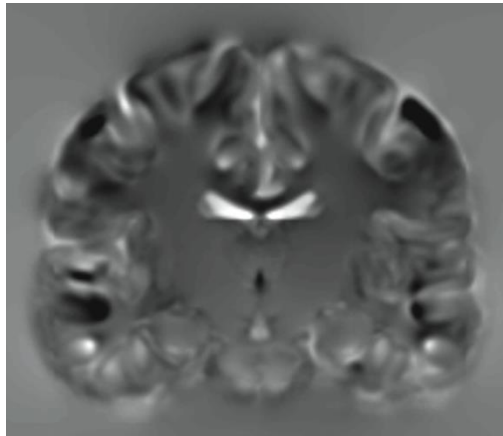

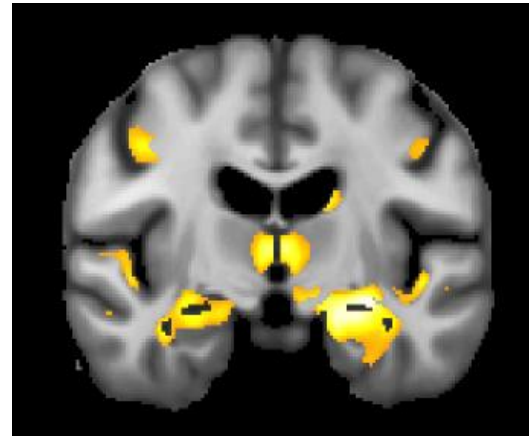

Voxel-Based Morphometry

- In essence VBM is Statistical Parametric Mapping of regional segmented tissue density or volume
- The exact interpretation of gray matter density or volume is complicated, and depends on the preprocessing steps used
 - It is not interpretable as neuronal packing density or other cytoarchitectonic tissue properties
 - The hope is that changes in these microscopic properties may lead to macro- or mesoscopic VBM-detectable differences
 - One technique is to use VBM in combination with other quantitative structural measures (diffusion, MT, R2*, SWI) to make biophysical inferences (example later)

VBM: Step-by-step overview



VBM overview

**** ALWAYS VISUALLY CHECK YOUR DATA ****

- Poor scan quality, artefacts, abnormal tissue (ischaemia, dural thickening), abnormal brains (hydrocephalus) relatively close rigid alignment (header issues)

1. Unified segmentation and spatial normalisation
 - i. More flexible groupwise normalisation using DARTEL/Shoot
2. Modulation to preserve tissue volume
 - i. Otherwise, tissue “density” (harder to interpret, registration errors)
 - ii. See also Radua et al. (2014) [[PMID:23933042](#)]
3. Optional computation of tissue totals/globals
4. Gaussian smoothing
5. Voxel-wise statistical analysis

VBM in pictures



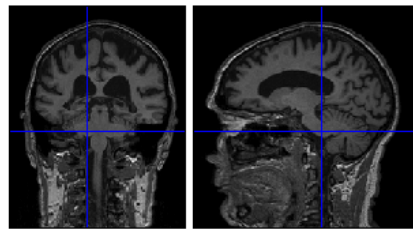

Structural image



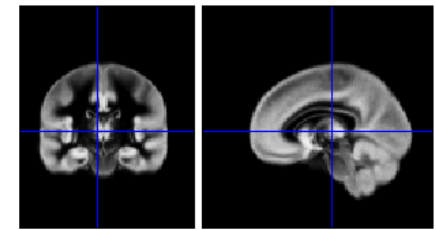

Grey TPM



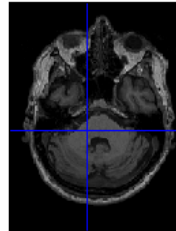

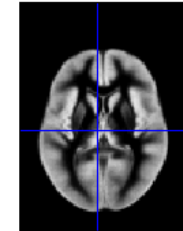

Segment



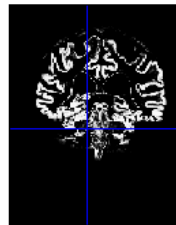

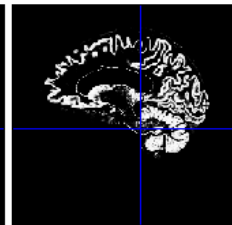

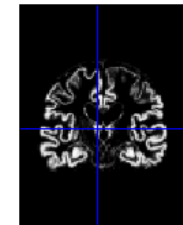

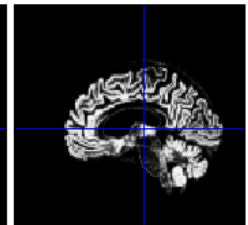

Normalise

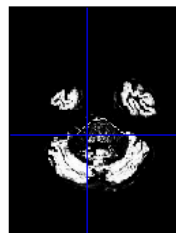

Native c1

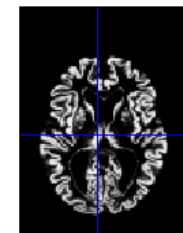

Warped wc1

VBM in pictures



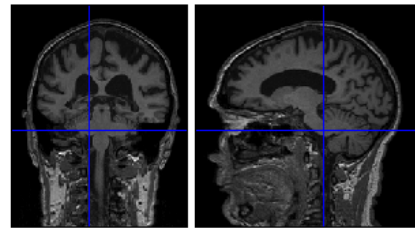

Structural image



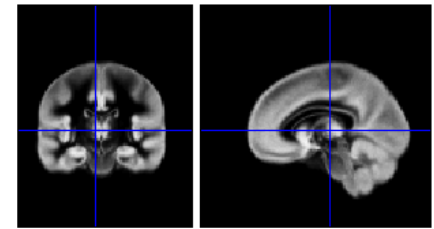

Grey TPM

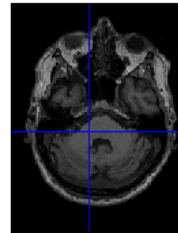

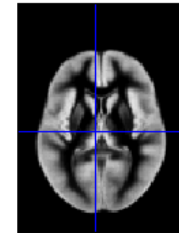

Segment

Normalise

Modulate

Smooth



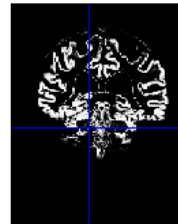

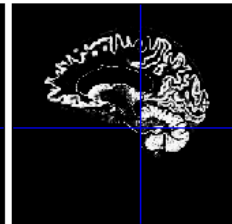

Native c1



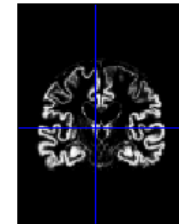

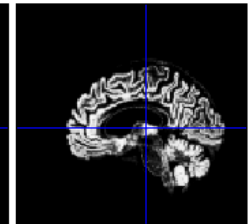

Warped wc1



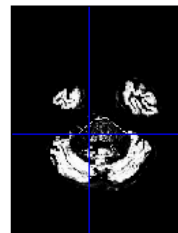

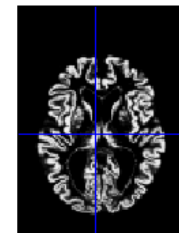

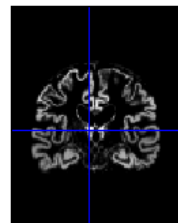

Modulated mwc1



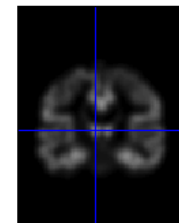

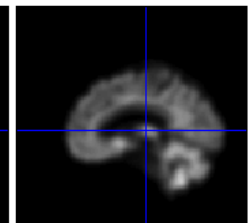

Smoothed smwc1



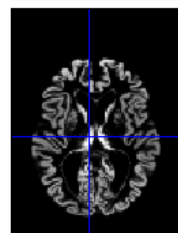

VBM in pictures



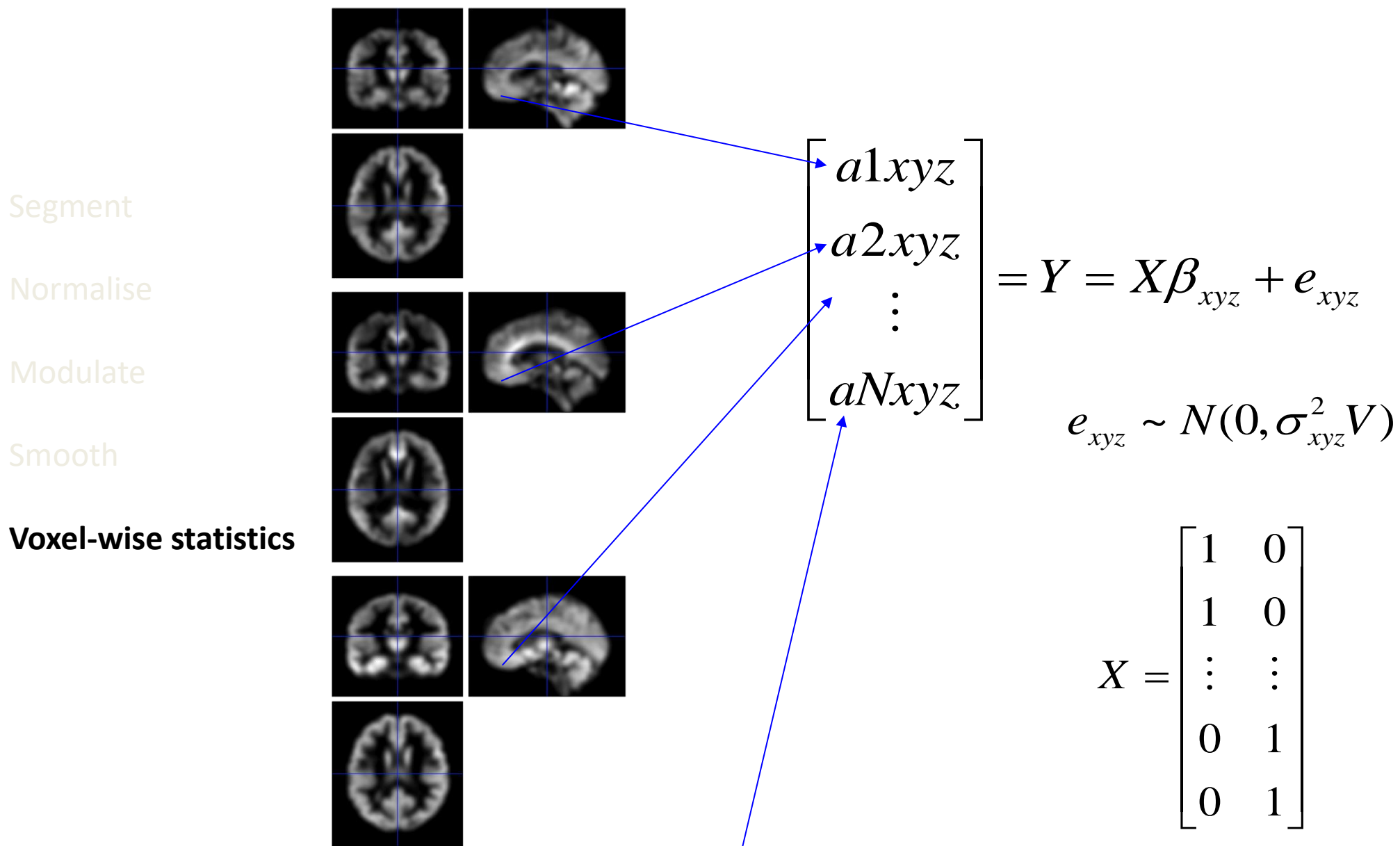

VBM in pictures

Segment

Normalise

Modulate

Smooth

Voxel-wise statistics



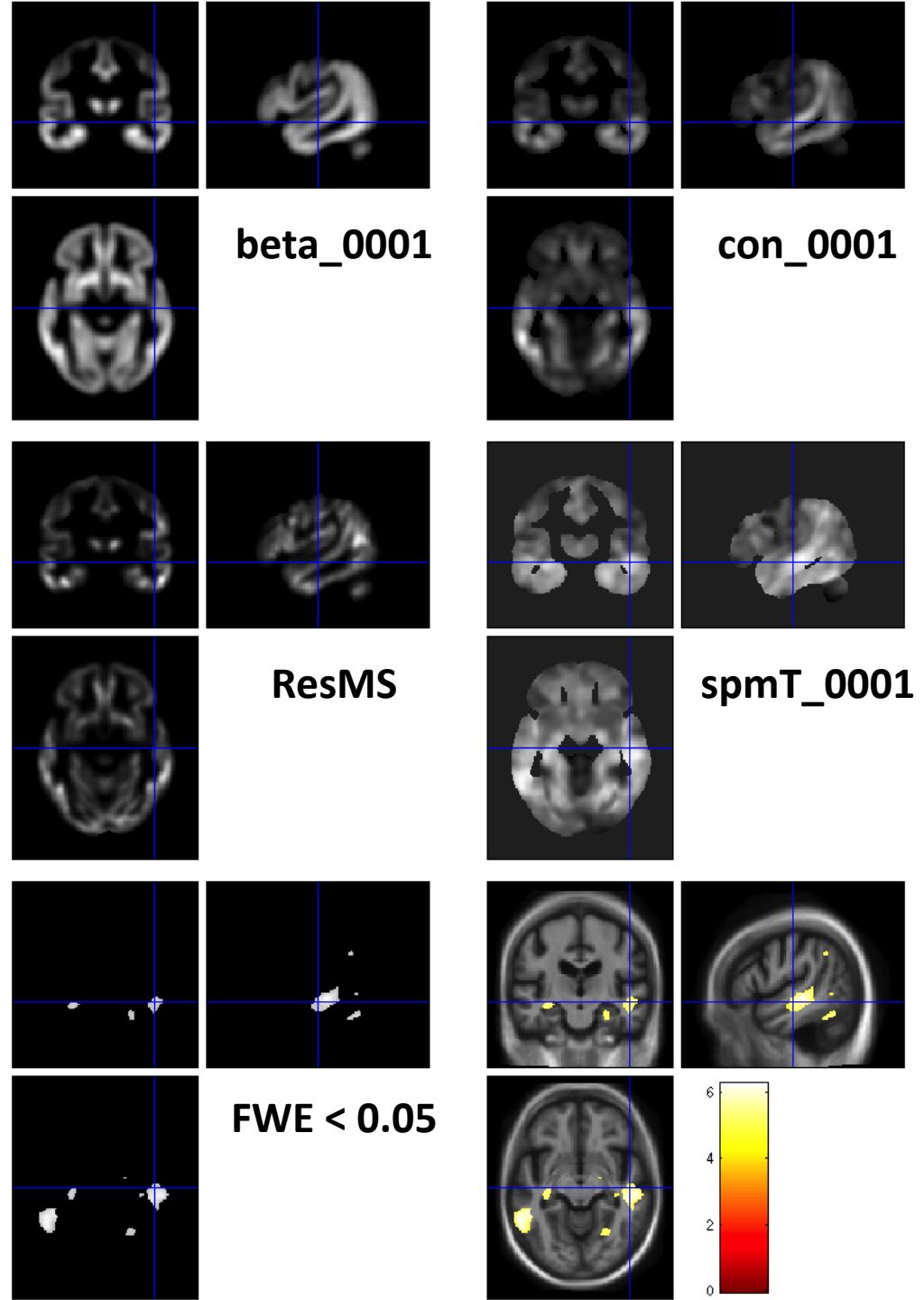

VBM SUBTLETIES

Modulation

How much to smooth

Interpreting results

Adjusting for total GM or Intracranial Volume

Statistical validity

Modulation

(“preserve amounts”)

- Multiplication of warped (normalised) tissue intensities so that their regional total is preserved
 - Can detect differences in completely registered areas
- Otherwise, we *preserve concentrations*, and are detecting *mesoscopic* effects that remain after approximate registration has removed the macroscopic effects
 - Flexible (not necessarily “perfect”) warping leaves less





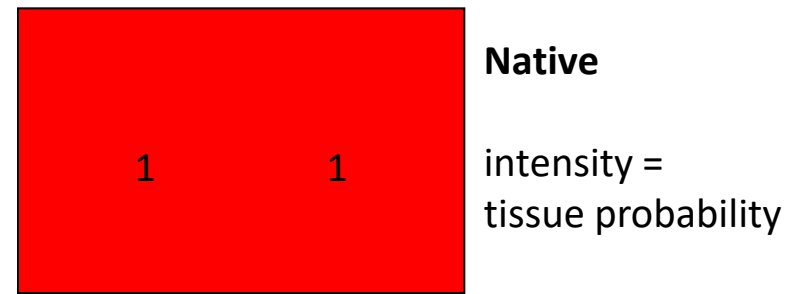

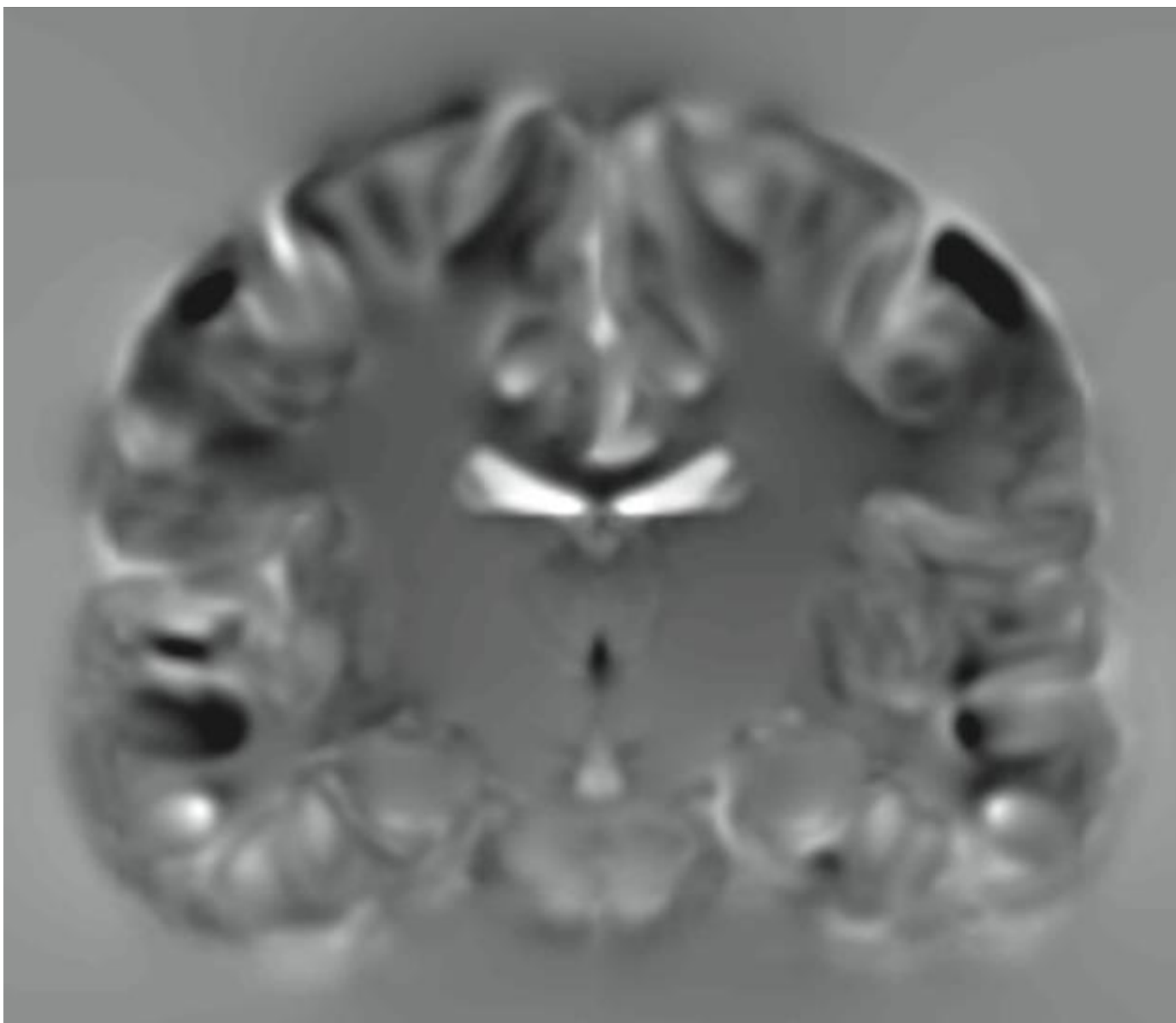

JACOBIAN DETERMINANT IMAGE (j_<image>.nii)

Smoothing

- The analysis will be most sensitive to effects that match the shape and size of the kernel
- The data will be more Gaussian and closer to a continuous random field for larger kernels
 - Usually recommend $\geq 6\text{mm}$
- Results will be rough and noise-like if too little smoothing is used
- Too much will lead to distributed, indistinct blobs (i.e. loss of spatial sensitivity)
 - Usually recommend $\leq 12\text{mm}$
- Small subcortical nuclei (e.g. STN/SN) represent a special case where $\ll 4\text{mm}$ may be warranted (see de Hollander *et al.*, 2015)

Smoothing

- The results below show two fairly extreme choices
 - 5mm on the left, and 16mm on the right

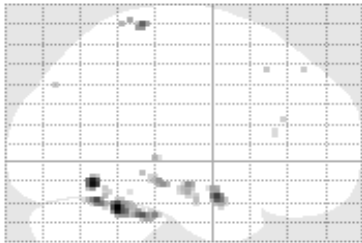

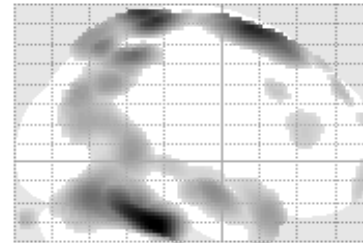

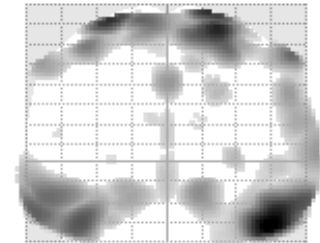

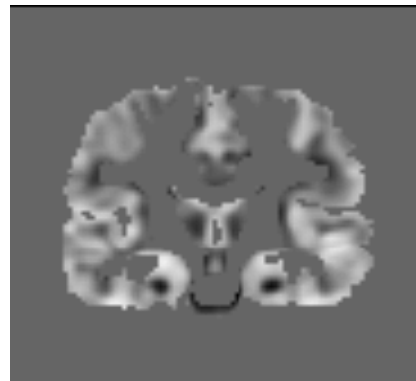

Smoothing as a locally weighted ROI



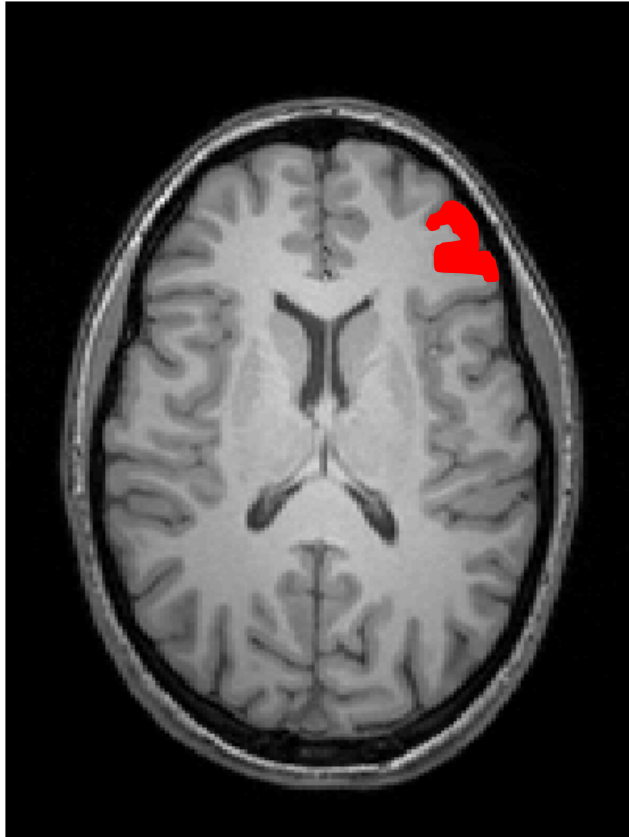

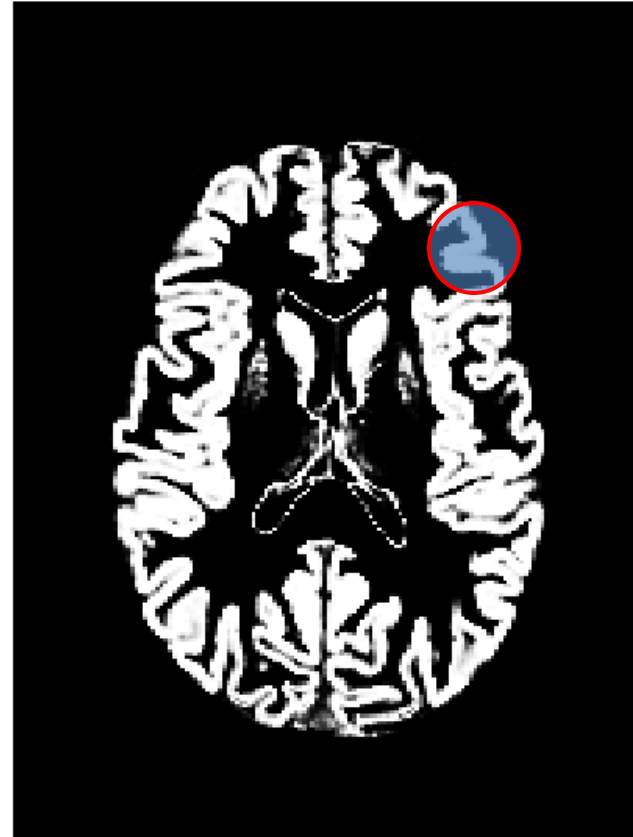

- $VBM > ROI$: no subjective (or arbitrary) boundaries
- $VBM < ROI$: harder to interpret blobs & characterise error

Interpreting findings



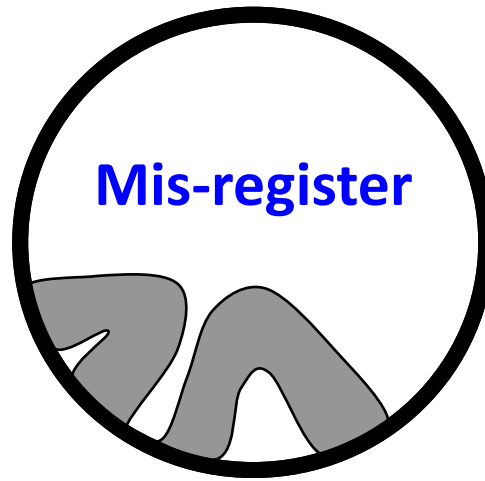

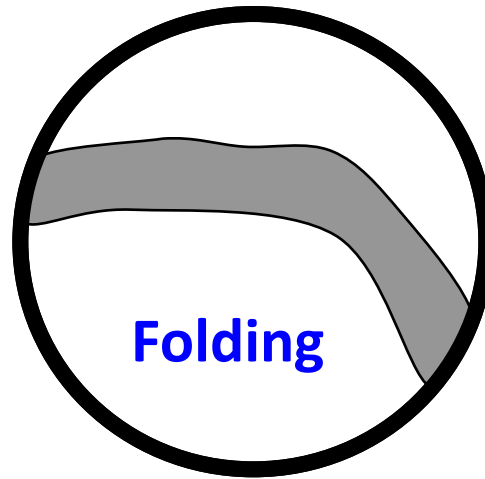

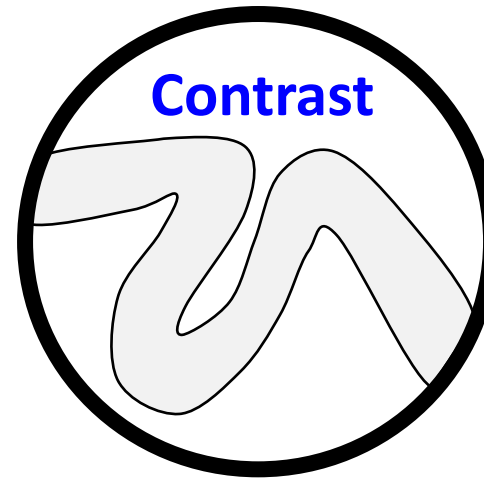

Adjustment for “nuisance” variables

- Anything which might explain some variability in regional volumes of interest should be considered
 - Age and gender are obvious and commonly used
 - Consider age & age² to allow quadratic effects
 - Site or scanner if more than one
 - (Note: model as factor, not covariate; multiple binary columns)*
- Total intracranial volume (TIV/ICV) often used for VBM
 - Changes interpretation when correlated with local volumes (shape is a multivariate concept... See next slide)
 - See also [Barnes et al. \(2010\)](#); [Malone et al. \(2015\)](#)

VBM's statistical validity

- Residuals are not normally distributed
 - Little impact for comparing reasonably sized groups
 - Potentially problematic for comparing single subjects or tiny patient groups with a larger control group
 - (Scarpazza et al, 2013; [DOI: 10.1016/j.neuroimage.2012.12.045](https://doi.org/10.1016/j.neuroimage.2012.12.045))
 - Mitigate with large amounts of smoothing
 - Or use nonparametric tests, e.g. permutation testing (SnPM)
 - Though also not suitable for single case versus control group...
- Smoothness is not spatially stationary
 - Bigger blobs expected by chance in smoother regions
 - NS toolbox <http://www.fil.ion.ucl.ac.uk/spm/ext/#NS>
- Voxel-wise FDR is common, but not recommended

NORMALISATION

Spatial normalisation with DARTEL/Shoot

- VBM is crucially dependent on registration performance
 - The limited flexibility of DCT normalisation has been criticised
 - Inverse transformations are useful, but not always well-defined
 - More flexible registration requires careful modelling and regularisation (prior belief about reasonable warping)
 - MNI/ICBM templates/priors are not universally representative
- The DARTEL toolbox combines several methodological advances to address these limitations
 - Voxel-wise DF, integrated flows, group-wise registration of GM & WM tissue segments to their (iteratively evolving) average

DARTEL average template evolution



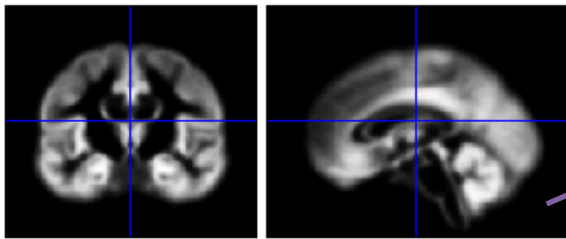

Rigid average
(Template_0)



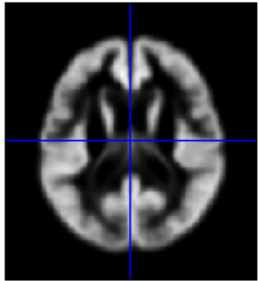

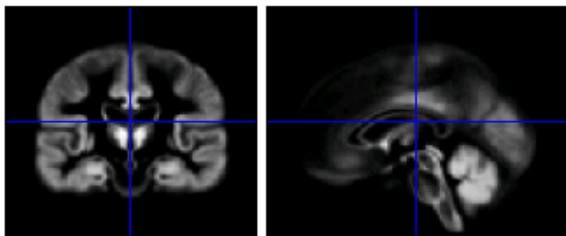

Average of
mwc1 using
segment/DCT



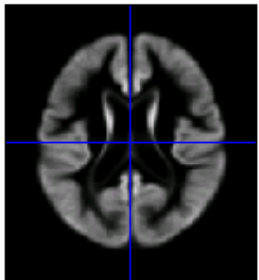

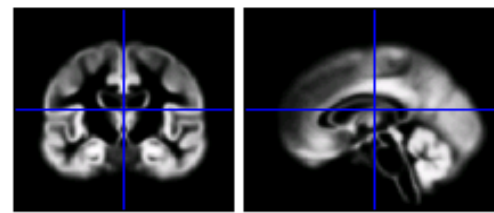

Template
1



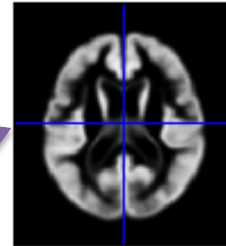

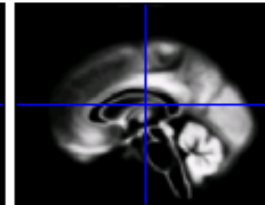

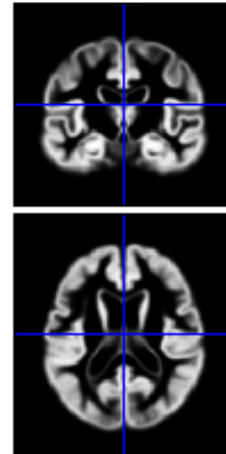

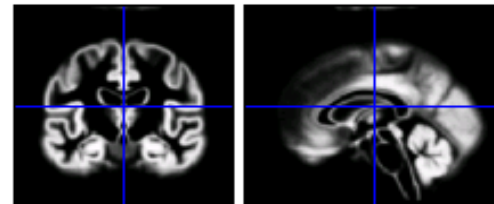

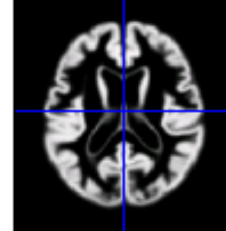

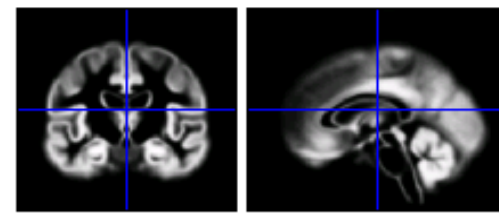

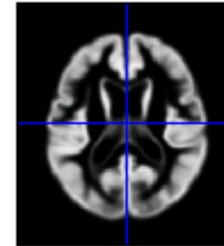

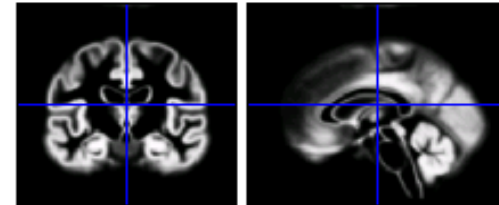

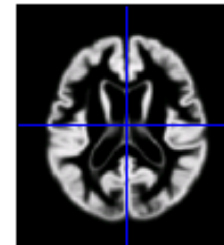

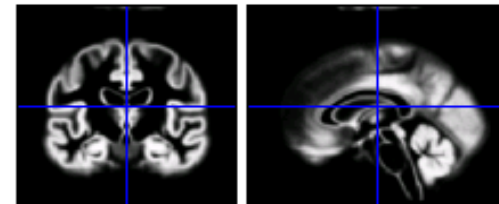

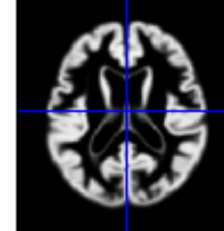

Template
6



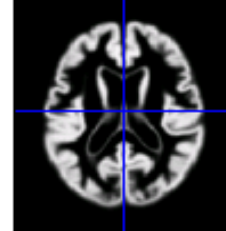

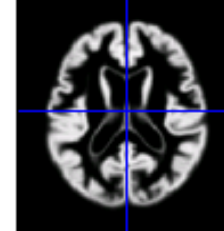

Two diffeomorphic approaches in SPM

Dartel.

- Uses the same small deformation composed multiple times.
- Faster than Geodesic Shooting.
- Gives similar deformations to Geodesic Shooting.
- Currently more additional utilities.

Geodesic Shooting

- Uses the optimal series of small deformations, which are composed together.
- More mathematically correct than Dartel.
- Gives nicer maps of volume change than Dartel.
- Likely to replace Dartel in future.

Group-wise alignment

- Template implicitly generated from data in study.
- Findings less biased by choice of template.

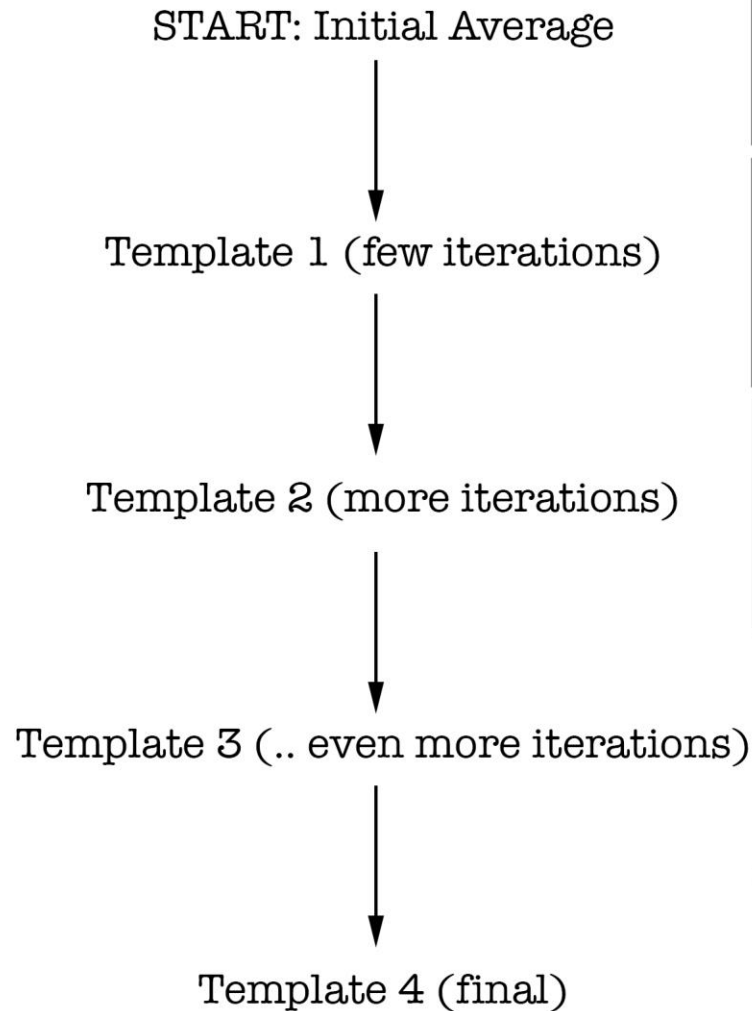

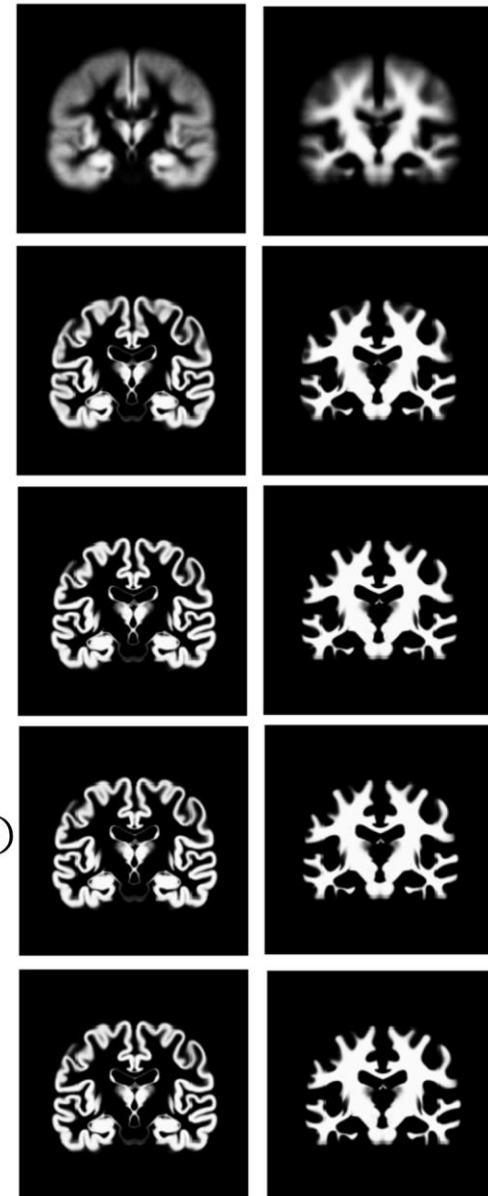

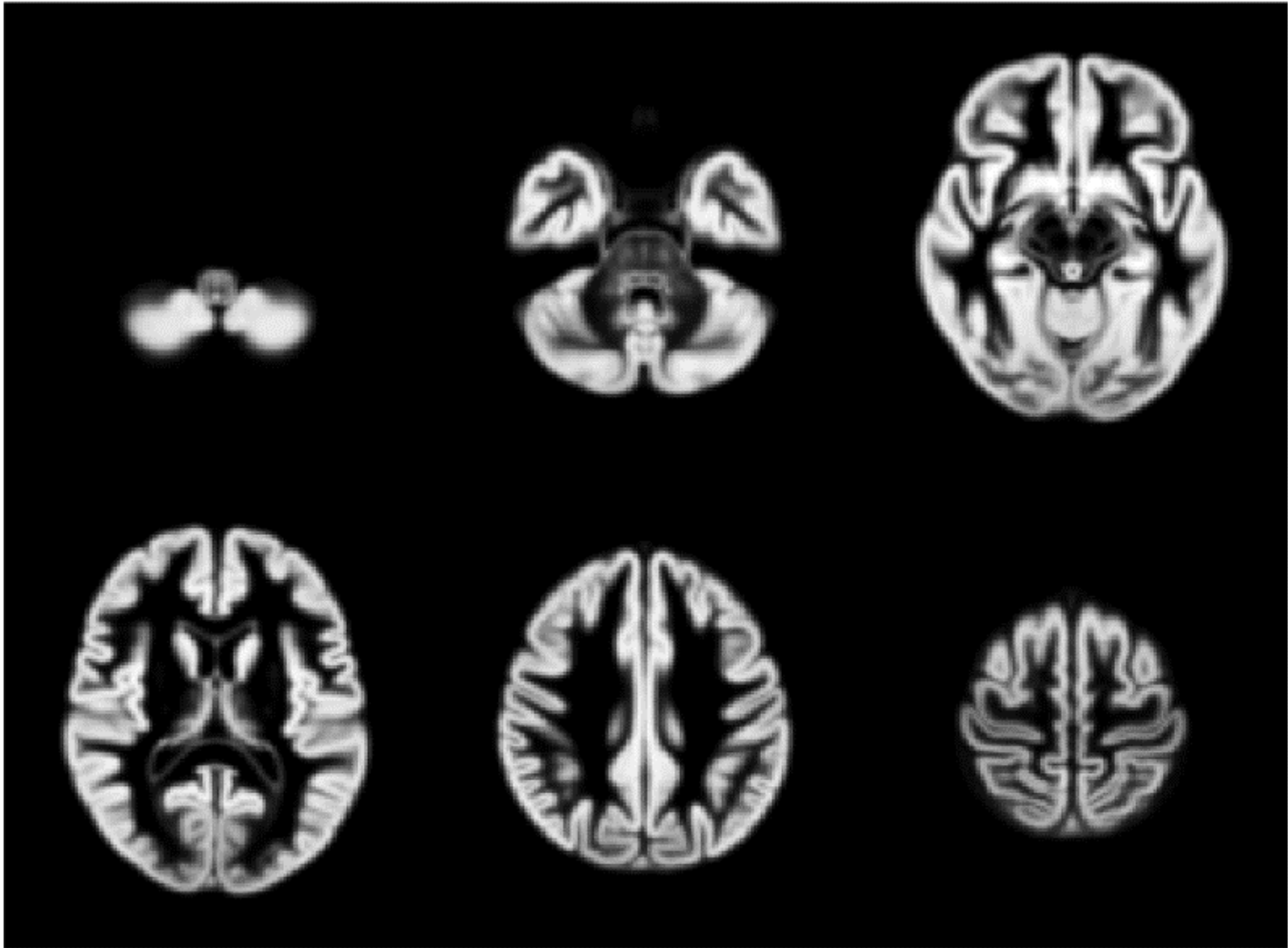

471 Subject Average (DARTEL)



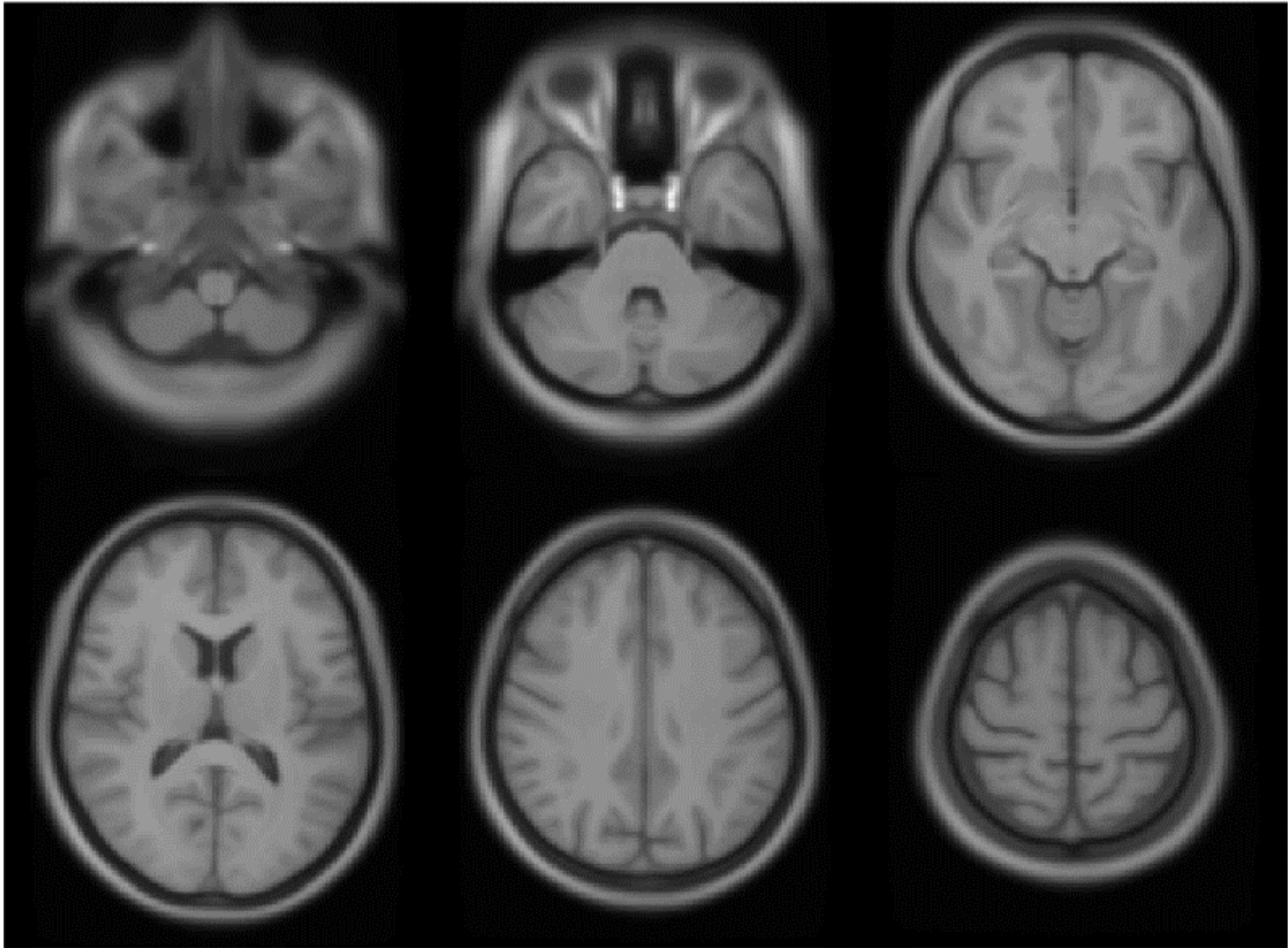

471 Subject Average



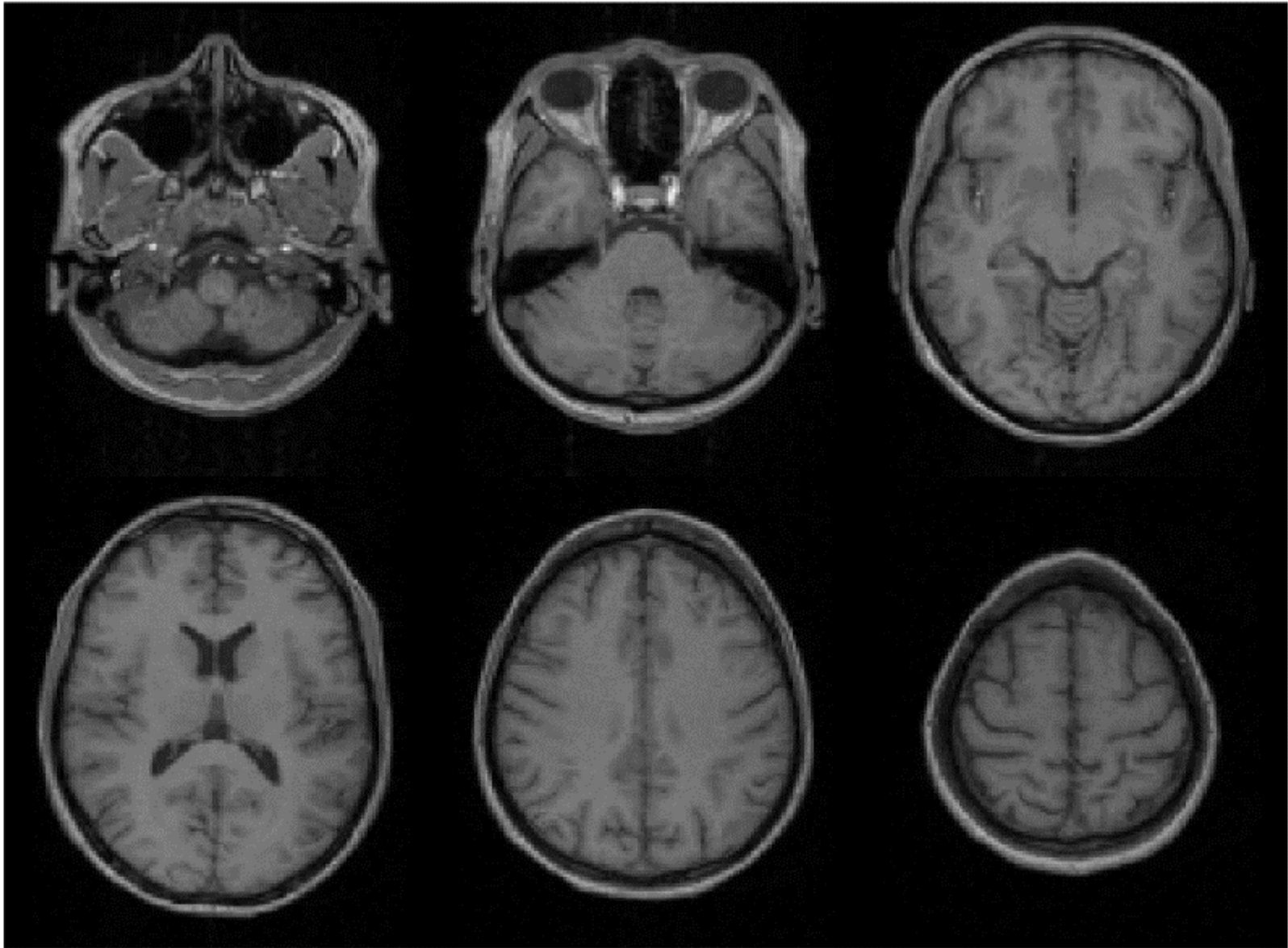

Subject 1



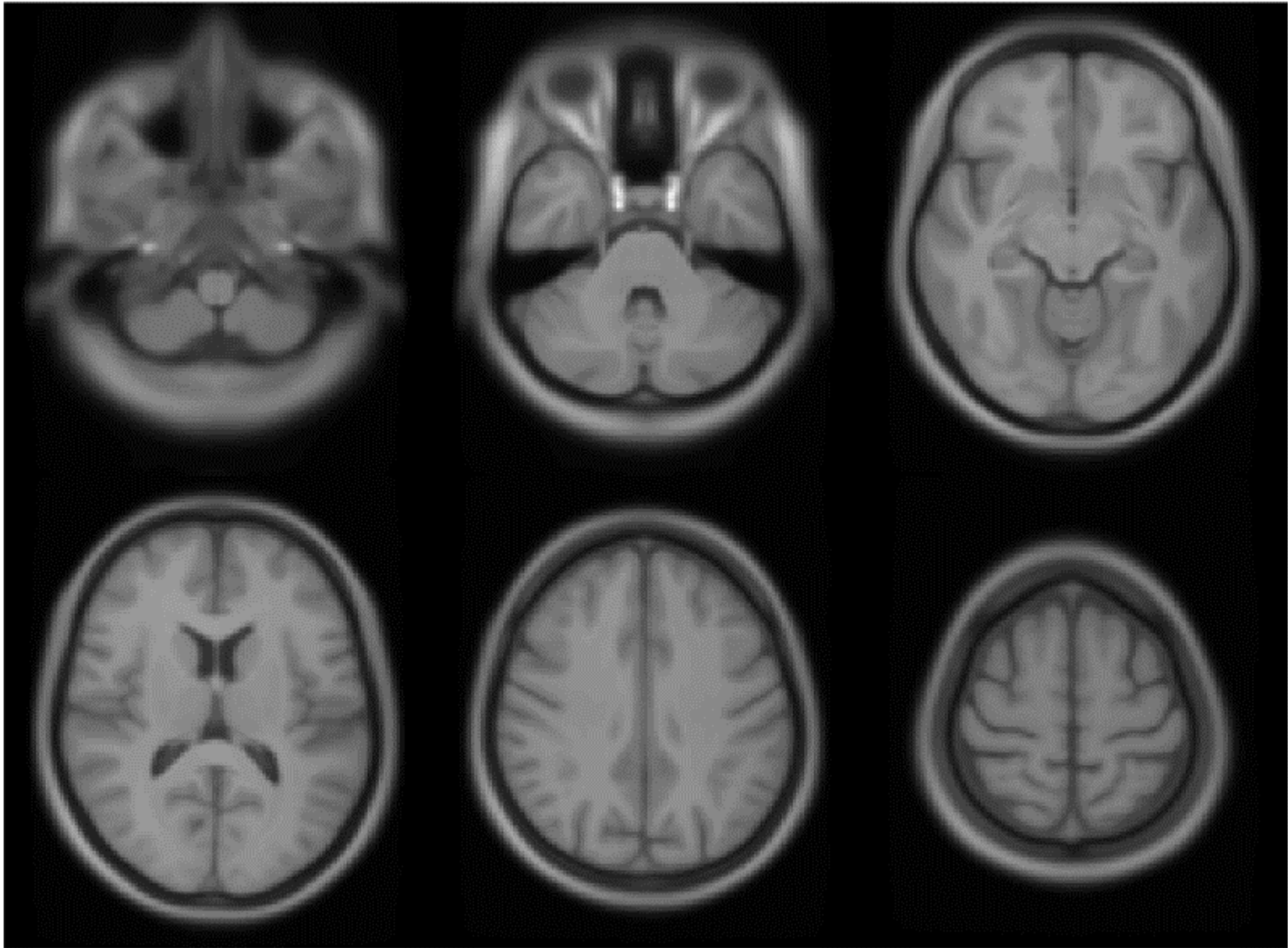

471 Subject Average



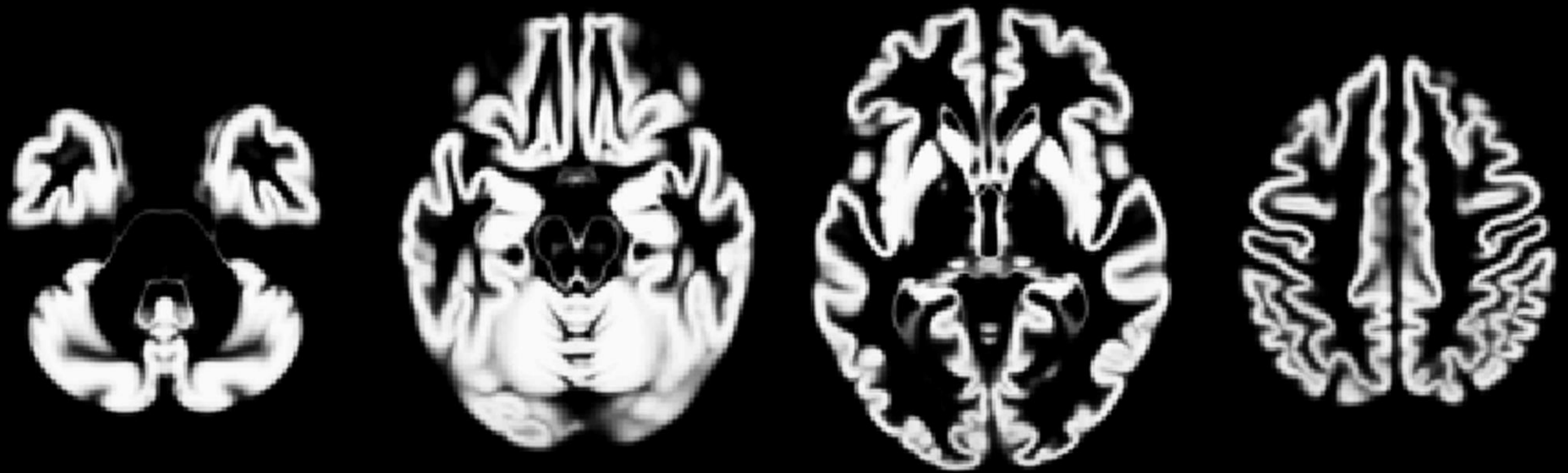

Shoot Group Average Template
N = 5632

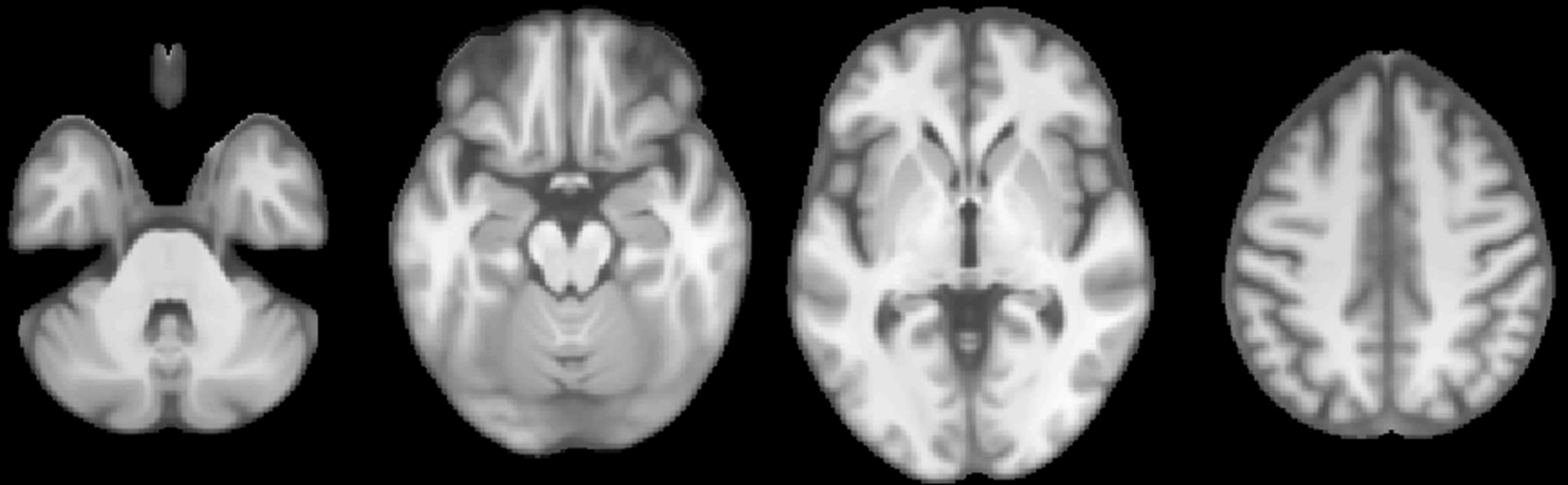

Shoot Group Average Template
N = 5632

Summary

- VBM performs voxel-wise statistical analysis on smoothed (modulated) normalised tissue segments
- SPM performs segmentation and spatial normalisation in a unified generative model
 - Based on Gaussian mixture modelling, with warped spatial prior probability maps, and multiplicative bias field
- Subsequent (non-unified) use of DARTEL or SHOOT toolboxes improves spatial normalisation for VBM
 - (and probably also fMRI...)

LONGITUDINAL ANALYSIS



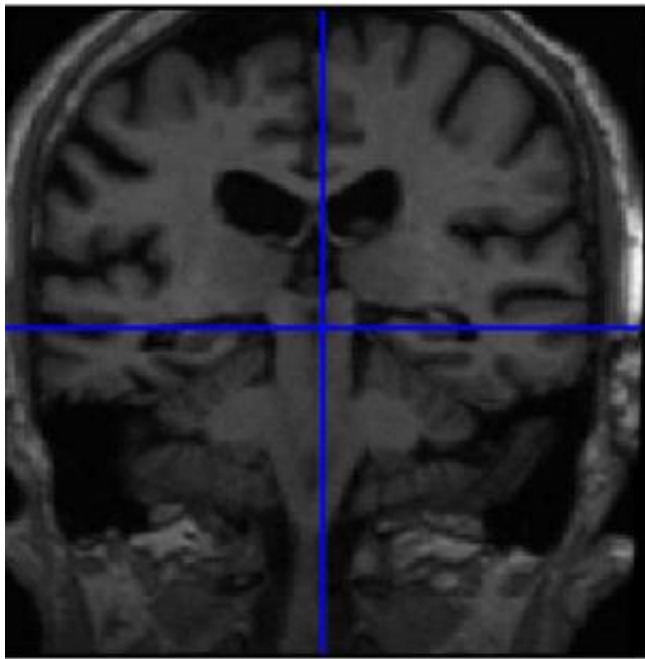

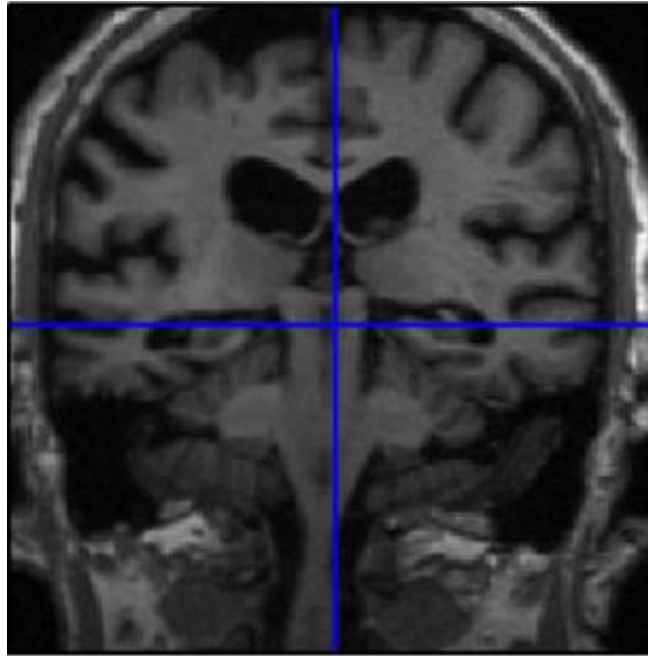

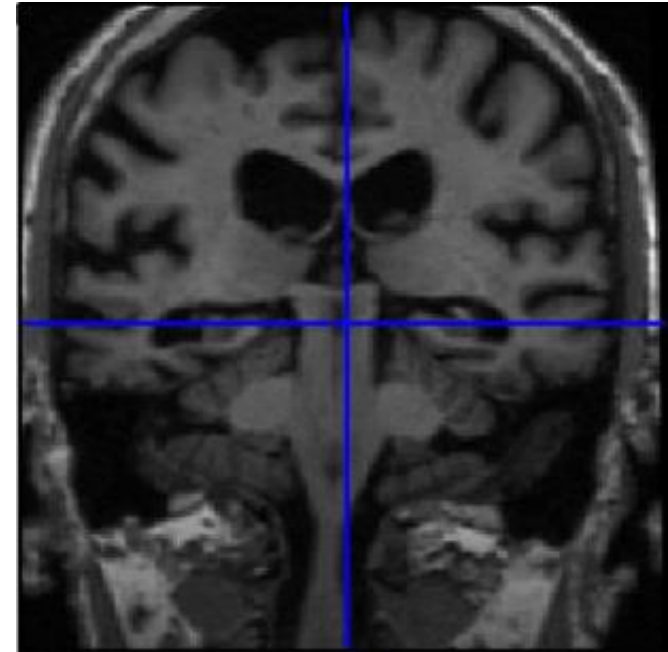

Longitudinal VBM – motivation

- Development, growth, plasticity, aging, degeneration, and treatment-response are inherently longitudinal
- Serial data have major advantages over multiple cross-sectional samples at different stages
- Increasing power
 - Subtlety of change over time vs. inter-individual variation
- Reducing confounds
 - Separating within-subject changes from cohort effects
 - Demonstrating causality with interventions

Longitudinal VBM – preprocessing

- Intra-subject registration over time is much more accurate than inter-subject normalisation
- Simple approach: rigid realignment within-subject
 - Apply one spatial normalisation to all timepoints
 - E.g. Draganski et al (2004) Nature 427: 311-312
- More sophisticated approaches use nonlinear within-subject registration
 - Information transferred to volume-change maps

Longitudinal VBM – asymmetry & bias

- Within-subject image processing often treats one time-point differently from the others
 - Later scans registered (rigidly or non-rigidly) to baseline
- Asymmetry can introduce methodological biases
 - E.g. only baseline has no registration interpolation error
 - Baseline seg. more accurate than propagated segs.
 - Change in later intervals more regularised/constrained

Longitudinal VBM – registration in SPM12

- Ashburner & Ridgway (2013) [[PMID: 23386806](#)]
- “Unified” rigid and non-rigid registration with model of differential intensity inhomogeneity (bias)
- “Generative” – each time-point is a reoriented, spatially warped, intensity biased version of avg.
- “Symmetric” with respect to permutation of images
- “Consistent” with direct registration between pair
- “Diffeomorphic” – complex warping without folding

Longitudinal VBM – modelling

- The longitudinal registration produces a within-subject average and maps of volume change relative to it
 - Can perform cross-sectional VBM (Dartel, etc.) on averages
 - Same spatial normalisation for volume-change maps
 - Can multiply volume change with GM, then smooth
- Simplest longitudinal statistical analysis: two-stage summary statistic approach (like in fMRI)
 - Contrast on the slope parameter for a linear regression against time within each subject (usual group analyses of con images)
 - For two time-points with interval approximately constant over subjects, equivalent to simple $\text{time}_2 - \text{time}_1$ difference image

Longitudinal Analysis Model

- Each individual is warped to their average
- Each average template will be warped to a total group average
- Each individual time-point will produce divergence & Jacobian image
- These can be used to calculate single “rate” maps
- By repeating the segment-warp steps on the average images, VBQ-type analysis can be performed on the warped rate maps



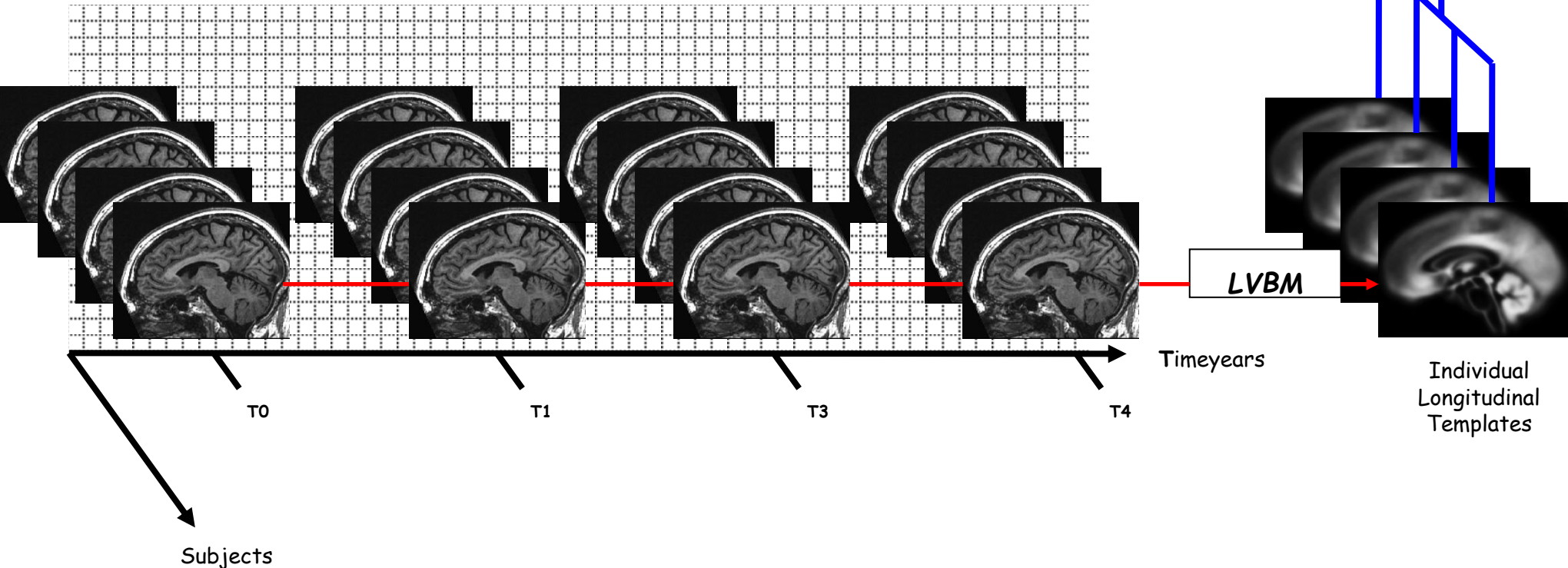

Two Longitudinal Scans

Two scans taken 6 years apart
(after rigid registration).



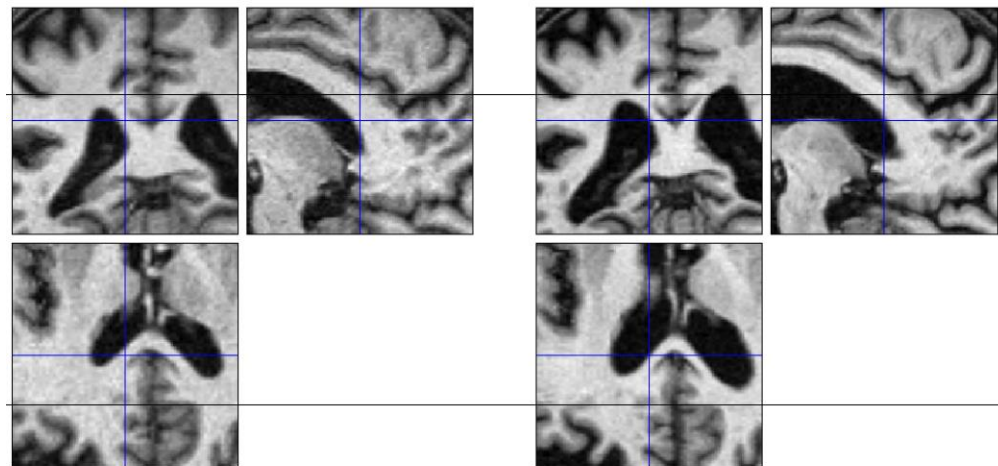

Oasis Data

Data from first 82 subjects (OAS2 0001 to OAS2 0099).

Computed average expansion/contraction rates for each subject.

Warped all data to common anatomical space.

Generated averages.



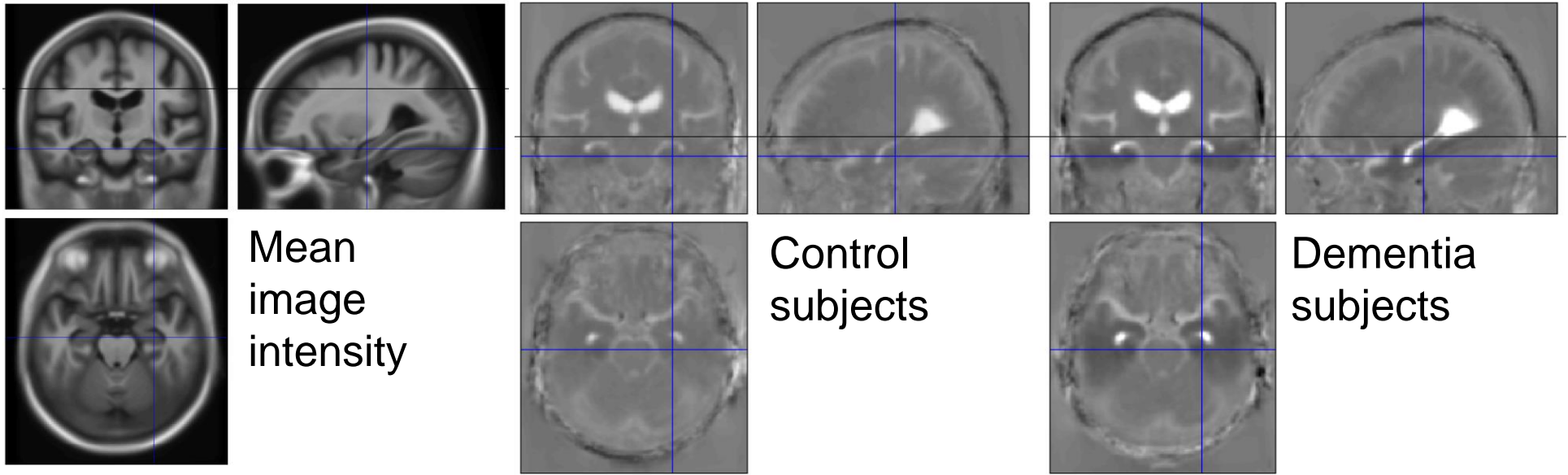

RATE OF BRAIN TISSUE LOSS

NORMAL
AGEING

PARKINSON'S
DISEASE



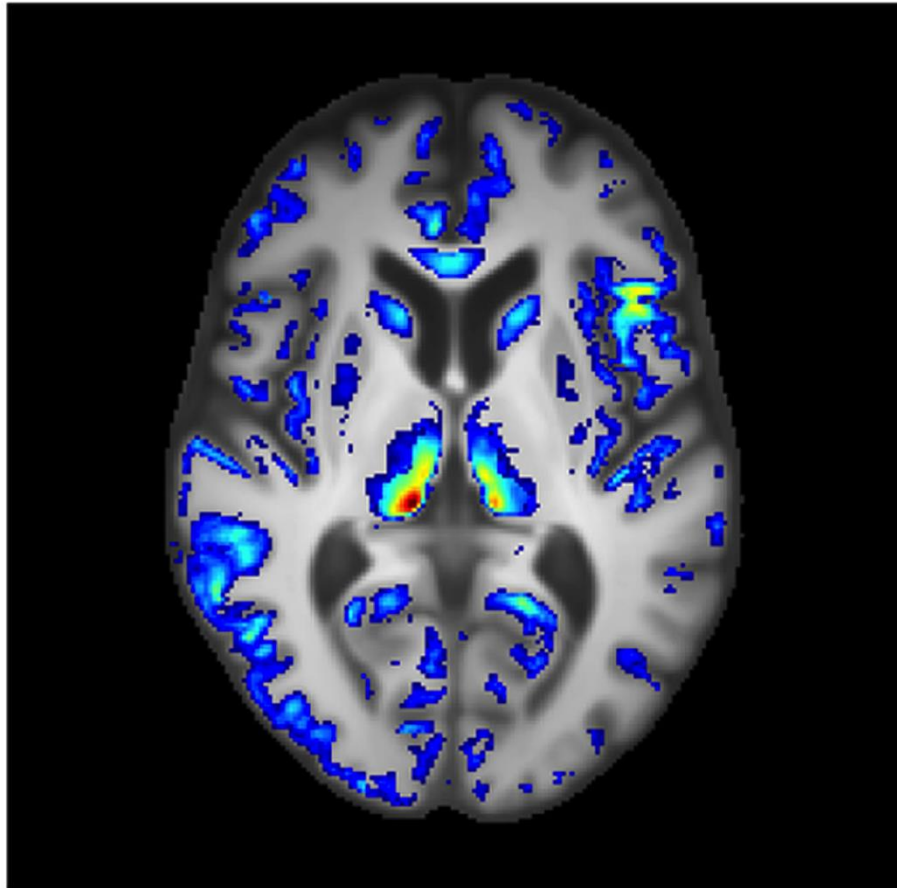

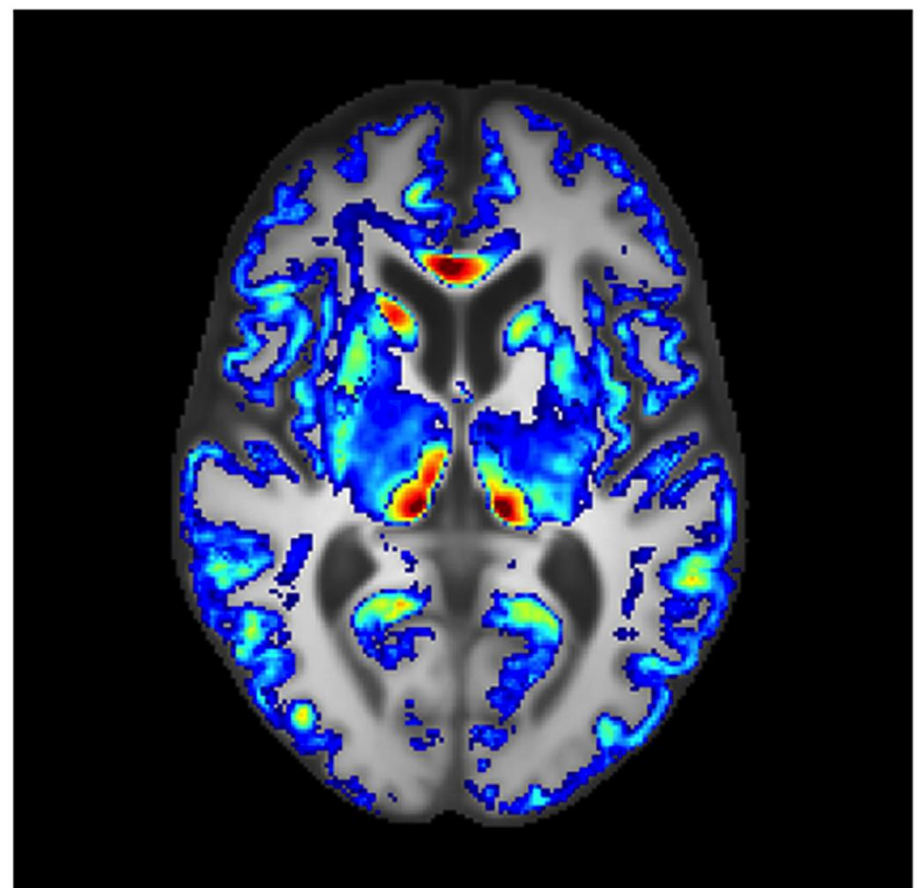

CONCLUSION

Introduced VBM & Potential uses

Tissue Segmentation

Statistics

VBM Subtleties

Normalisation via DARTEL/SHOOT

Longitudinal Toolbox

There is a lot more(!):

Quantitative MRI, Voxel based quantification, Cortical thickness analysis, lesion analysis, structural covariance, combining with multivariate machine learning techniques.. etc.,

